3. 大腸癌粘膜切除

80歲台女性
直腸
LST(顆粒均一型)





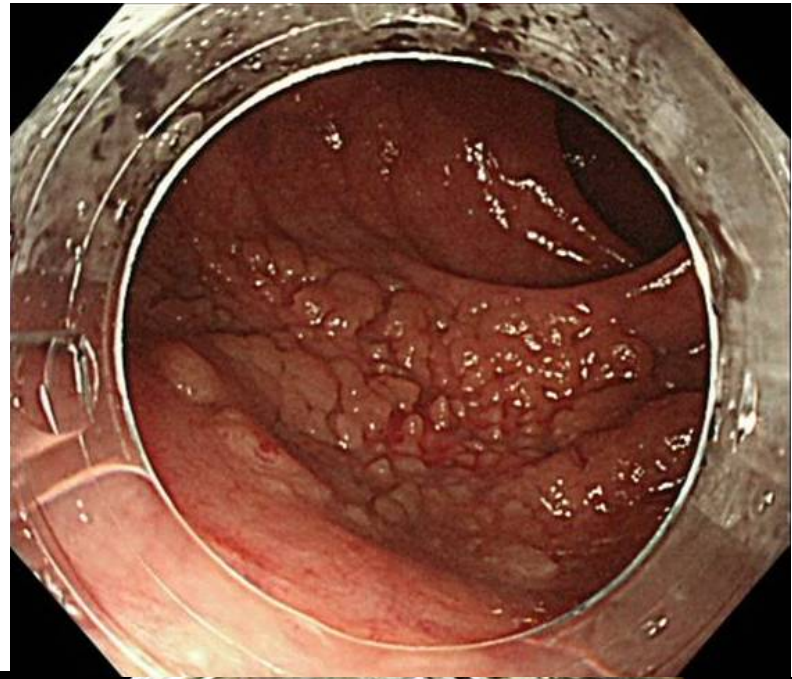

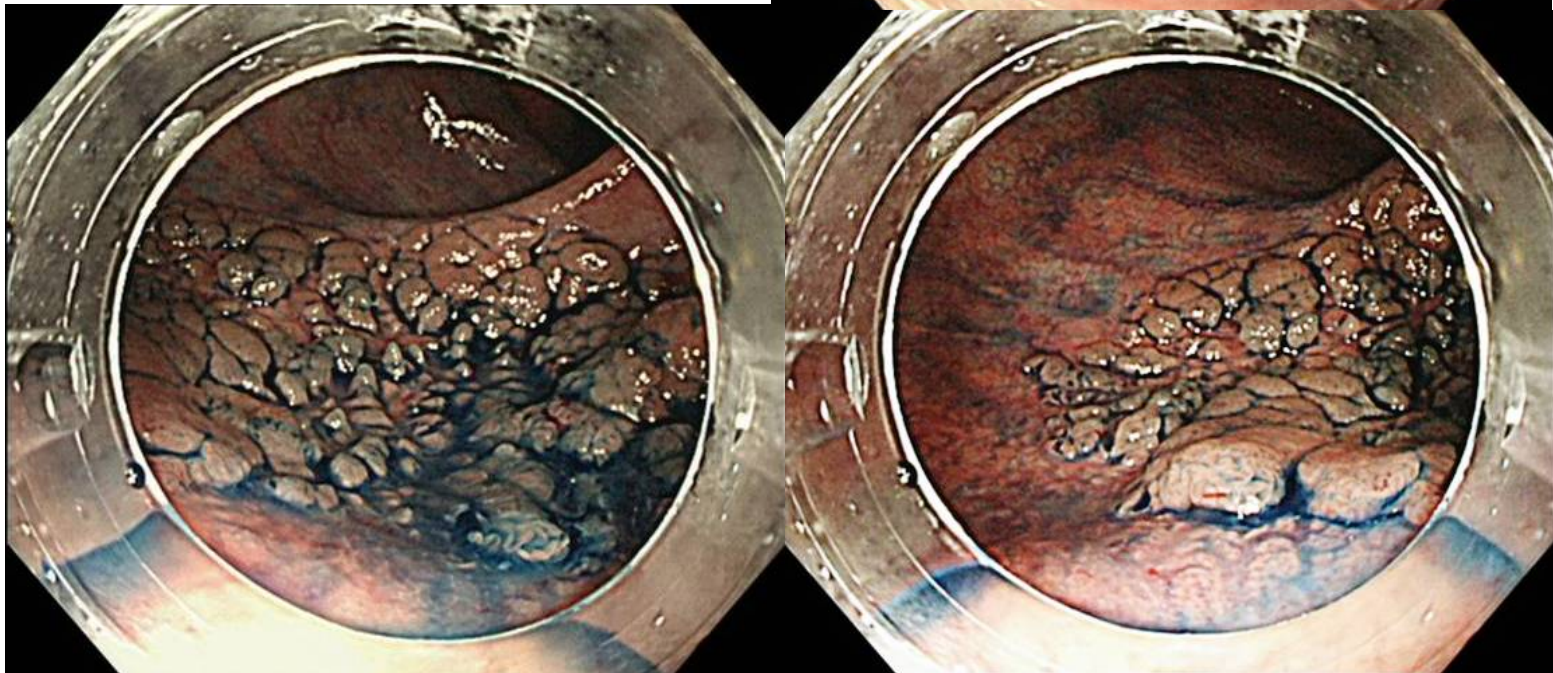

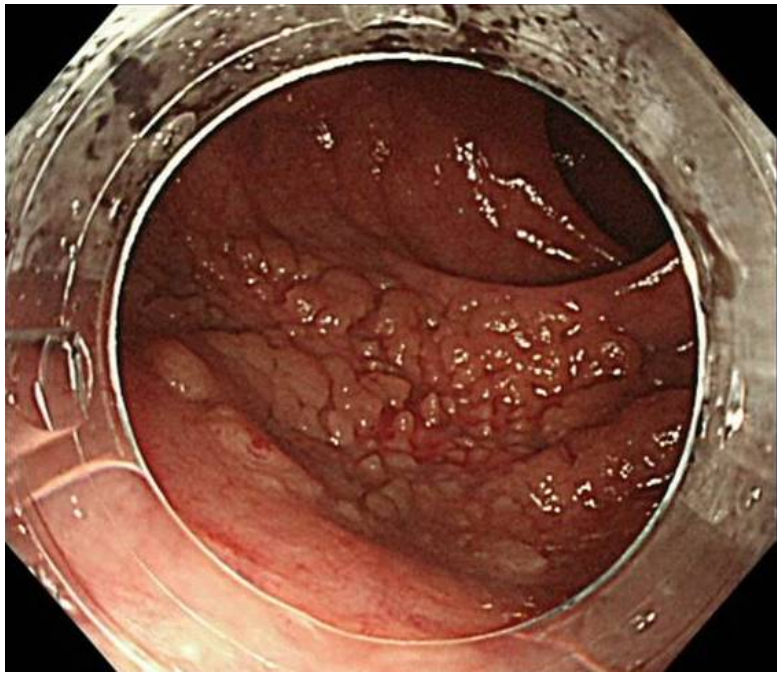

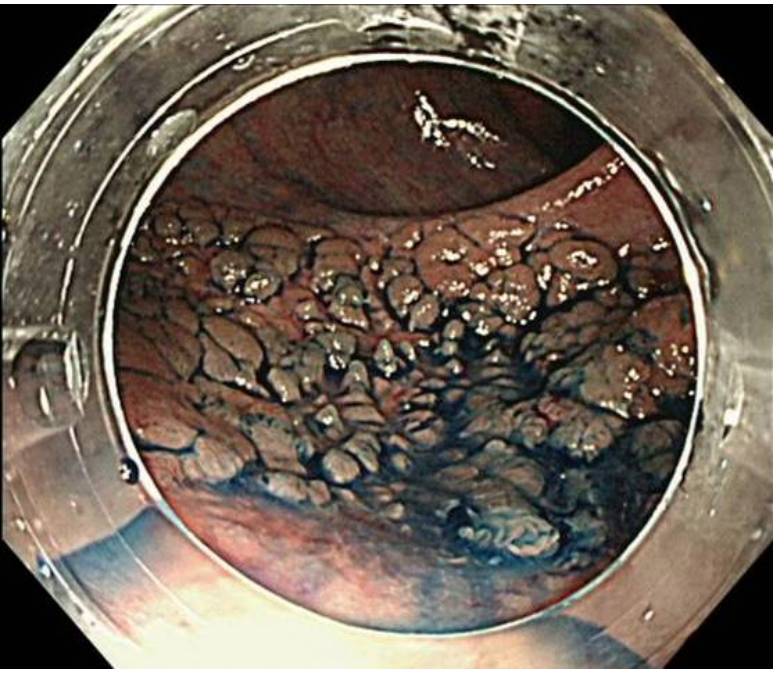

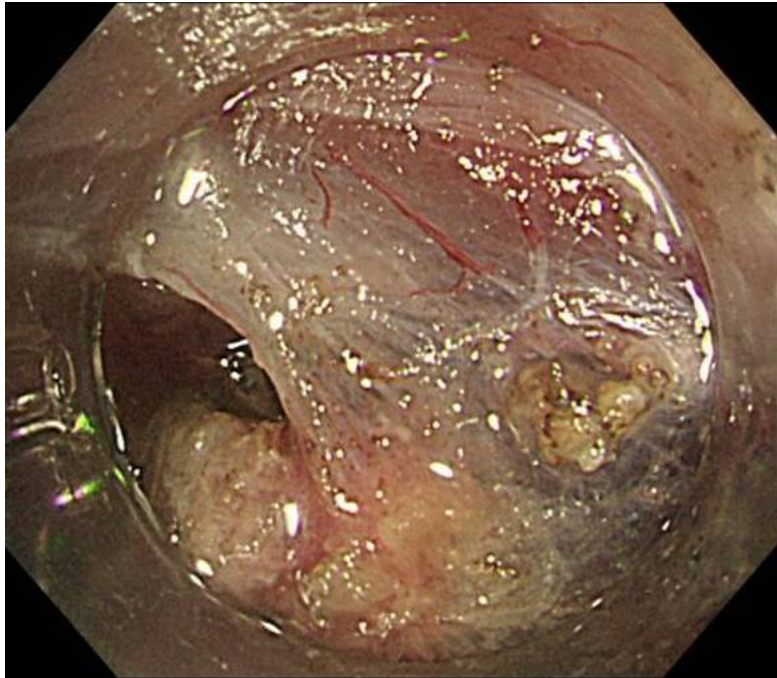

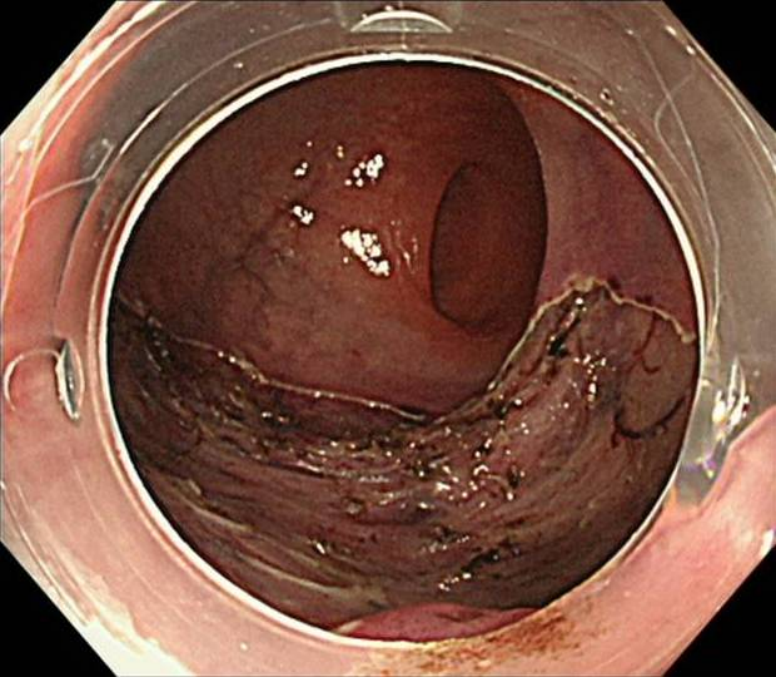

切除標本48×40mm



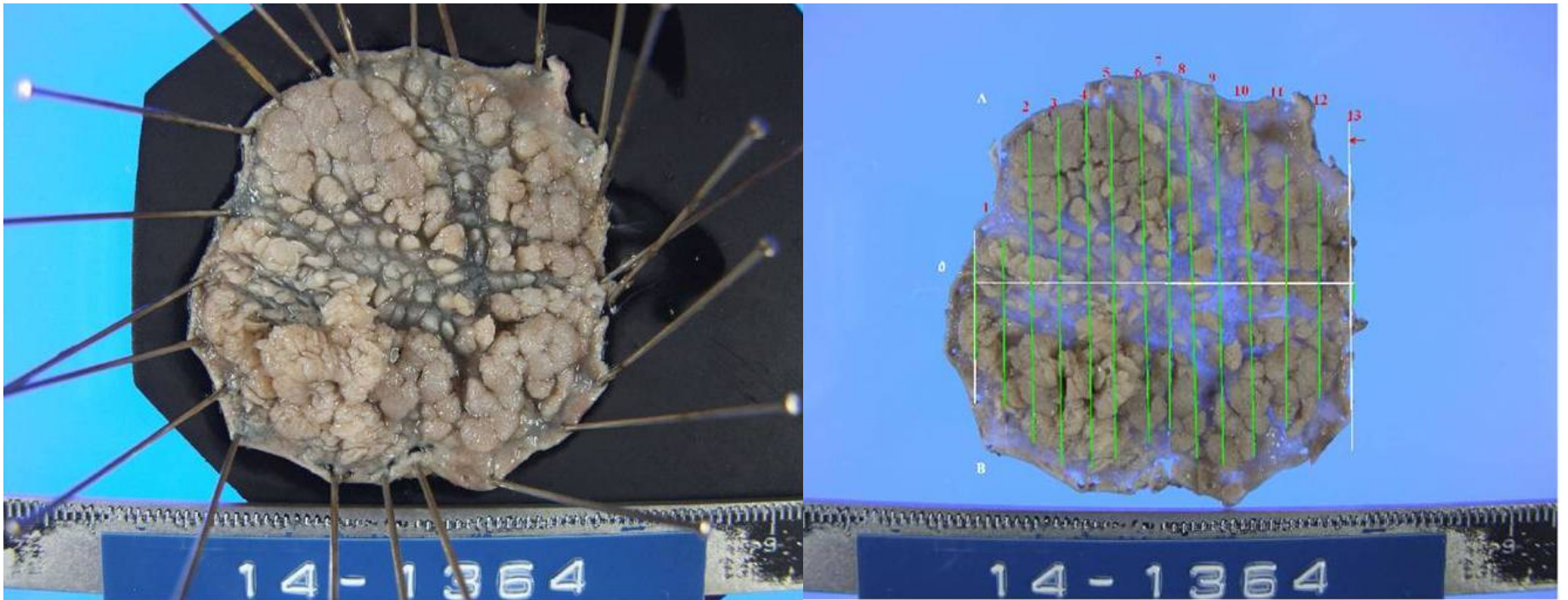

Rectum, ESD, tubulovillous adenoma with moderate to severe atypia,